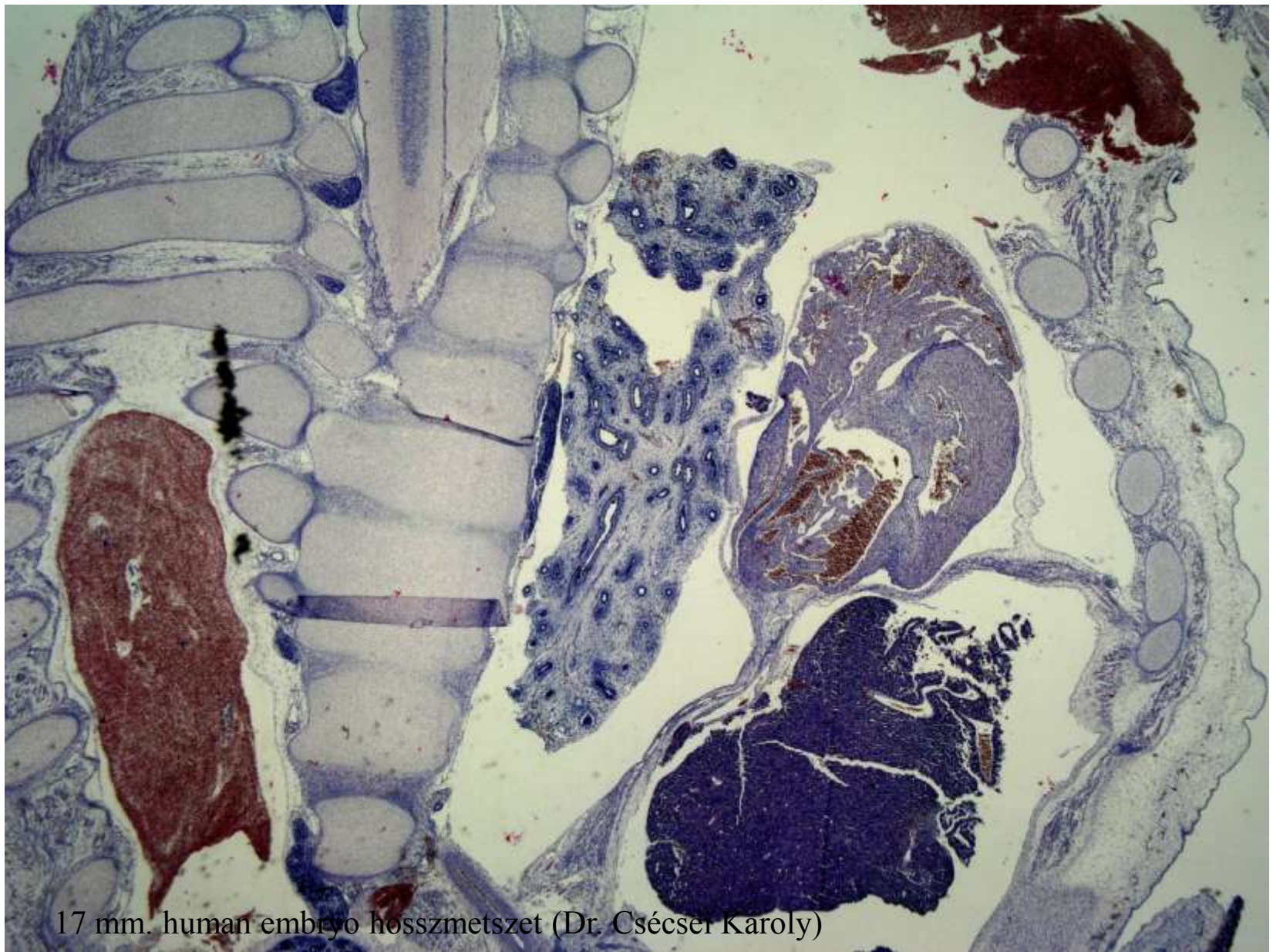
17 mm. human embryo hosszmetset (Dr. Csécsel Károly)

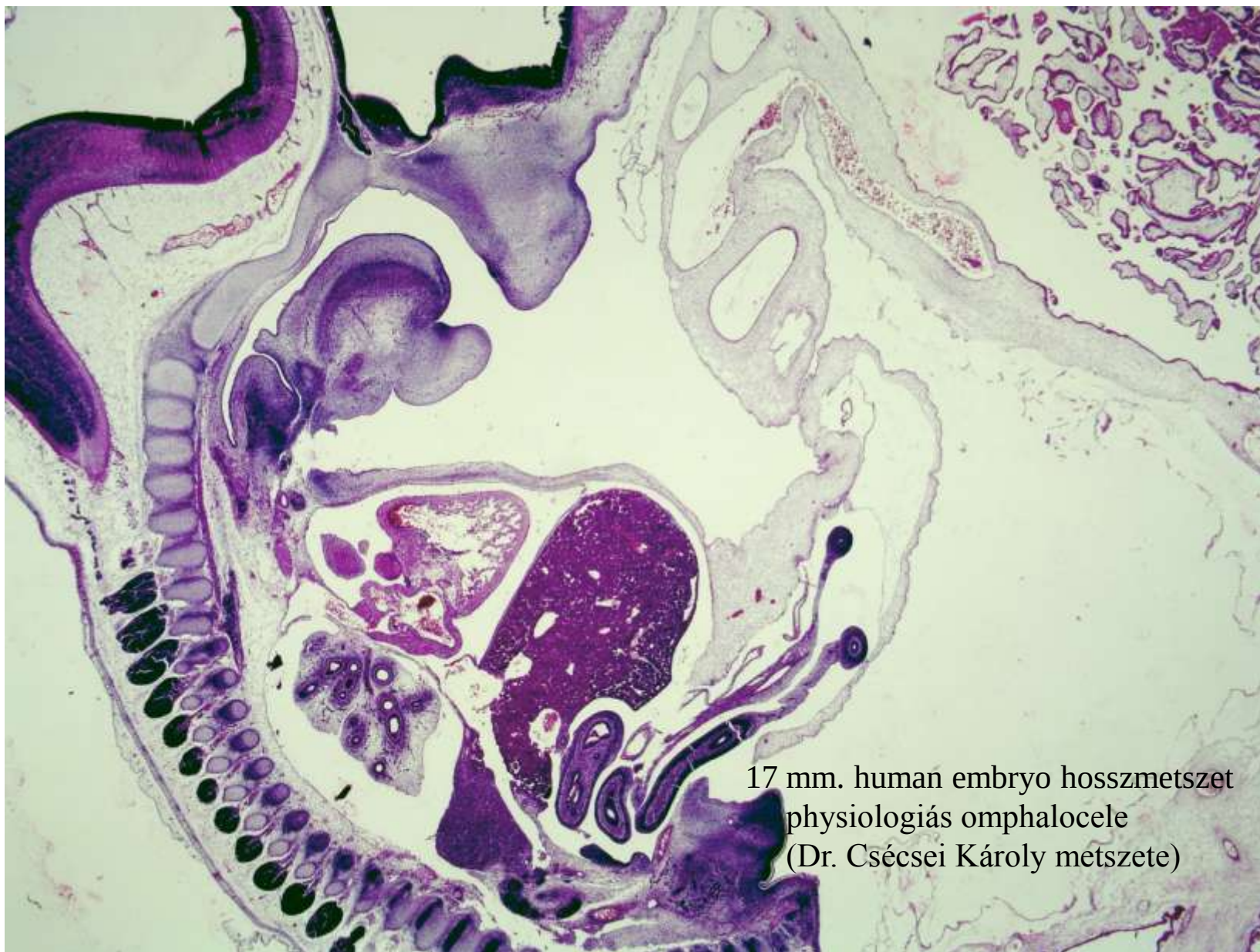

17 mm. human embryo hosszmetset
physiologiás omphalocele
(Dr. Csécei Károly metszete)

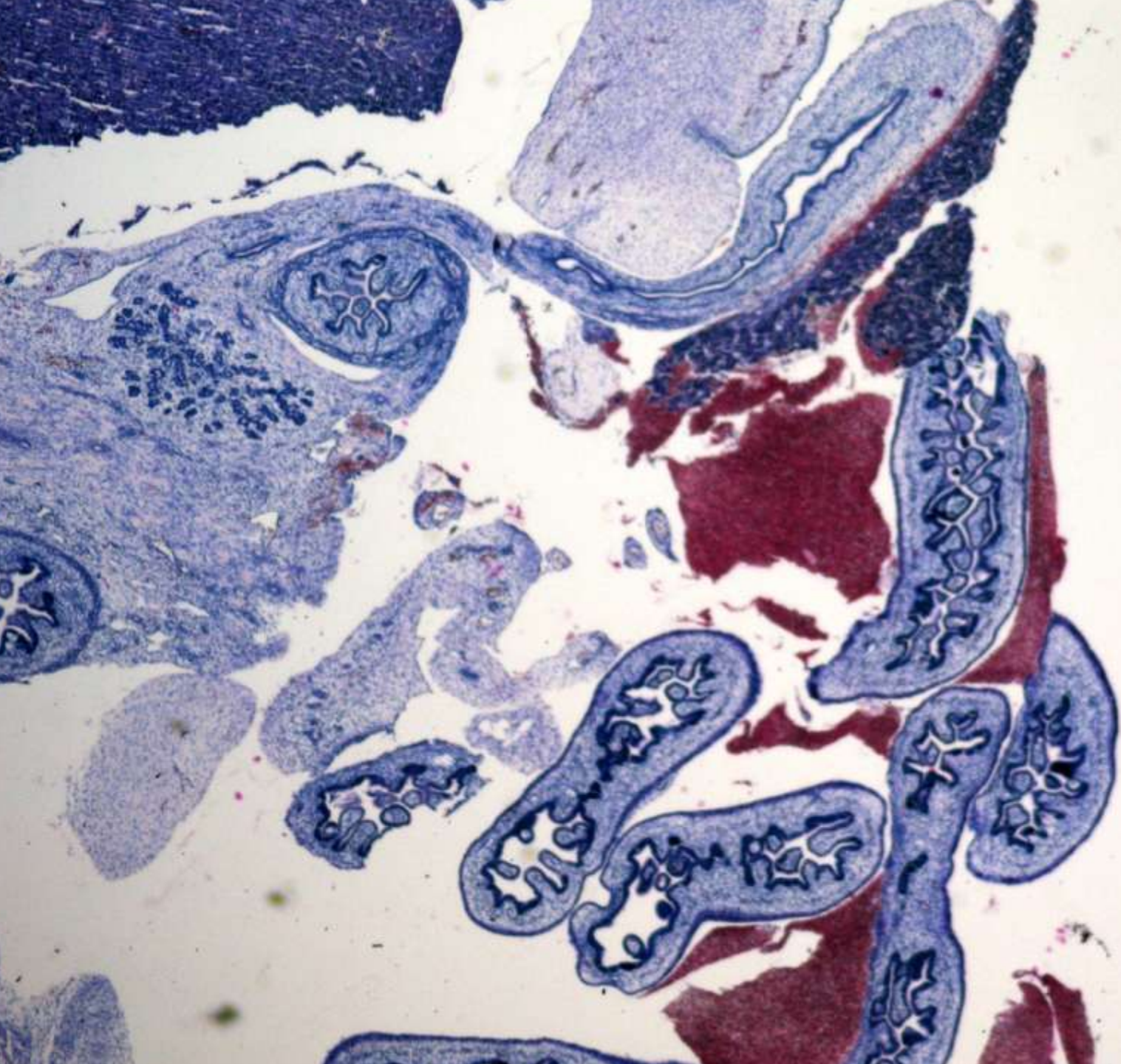

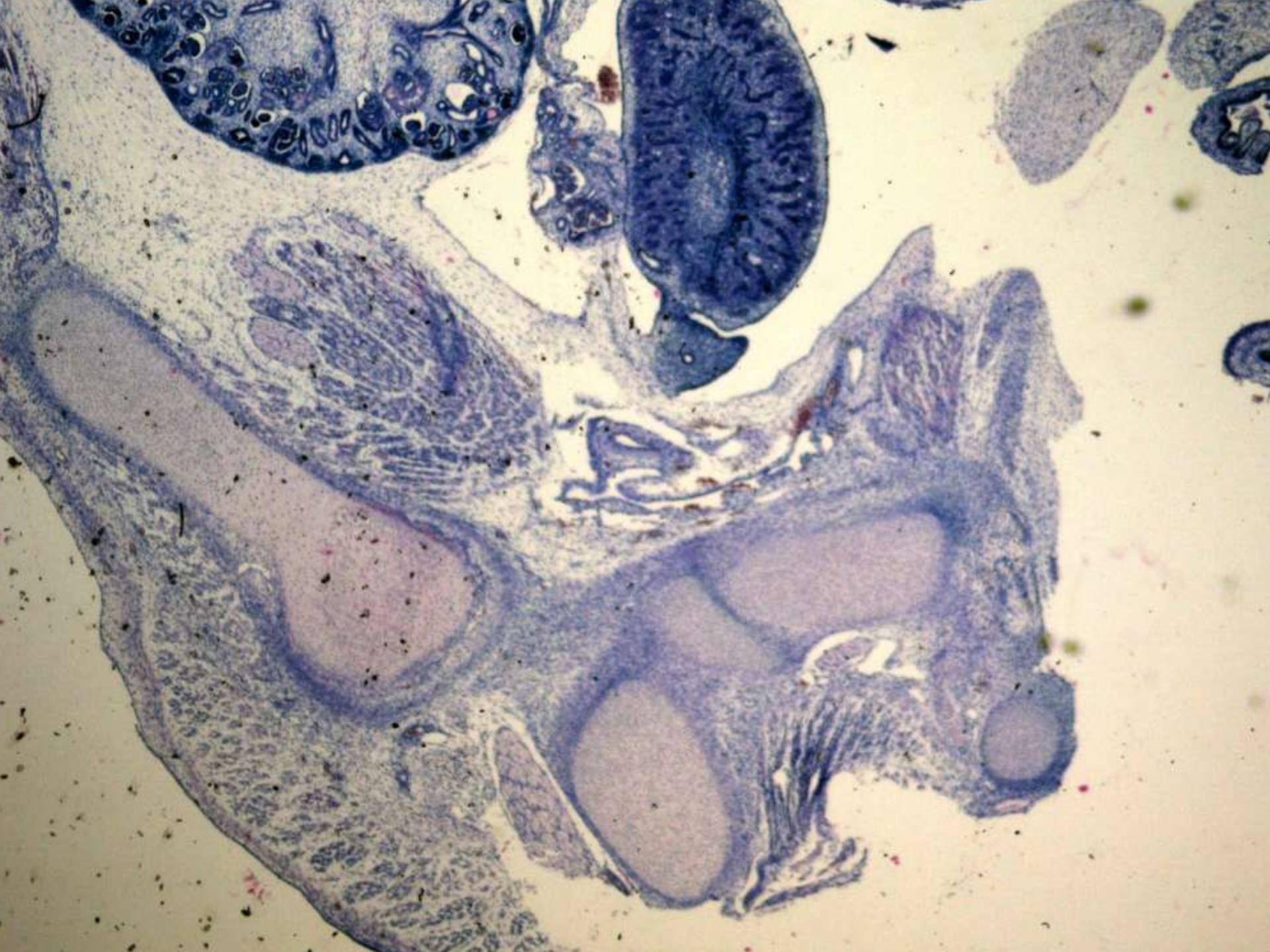

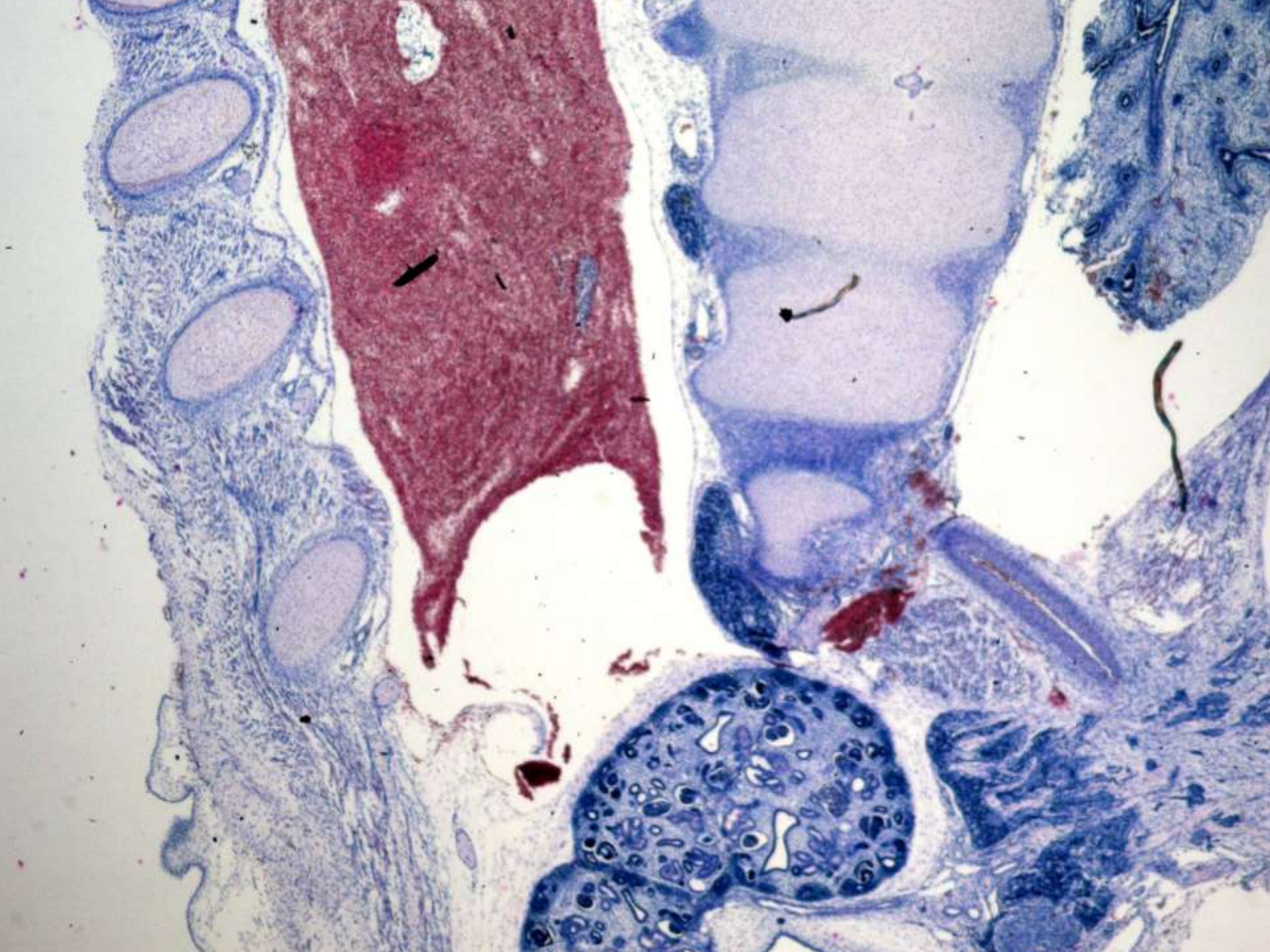

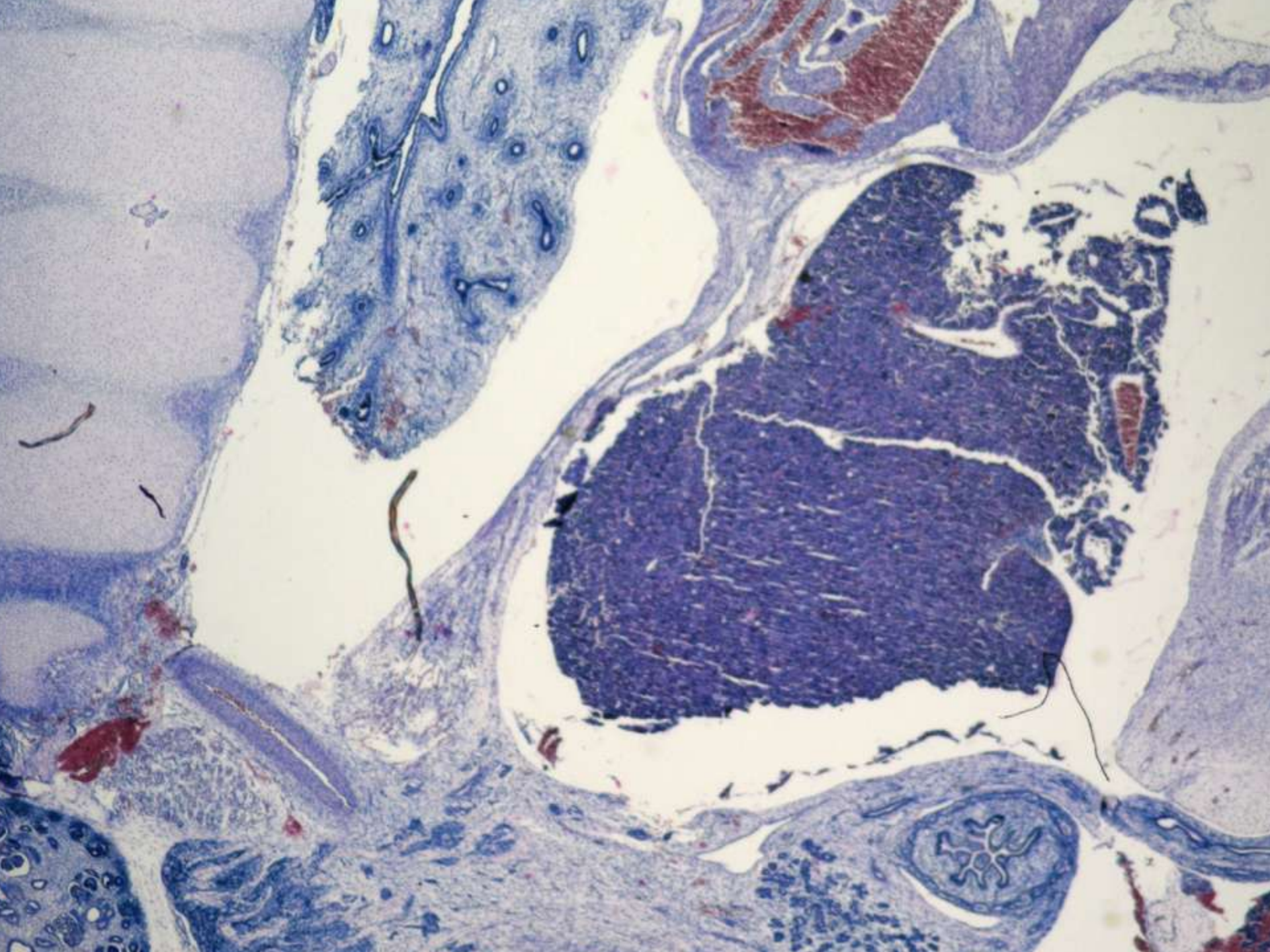

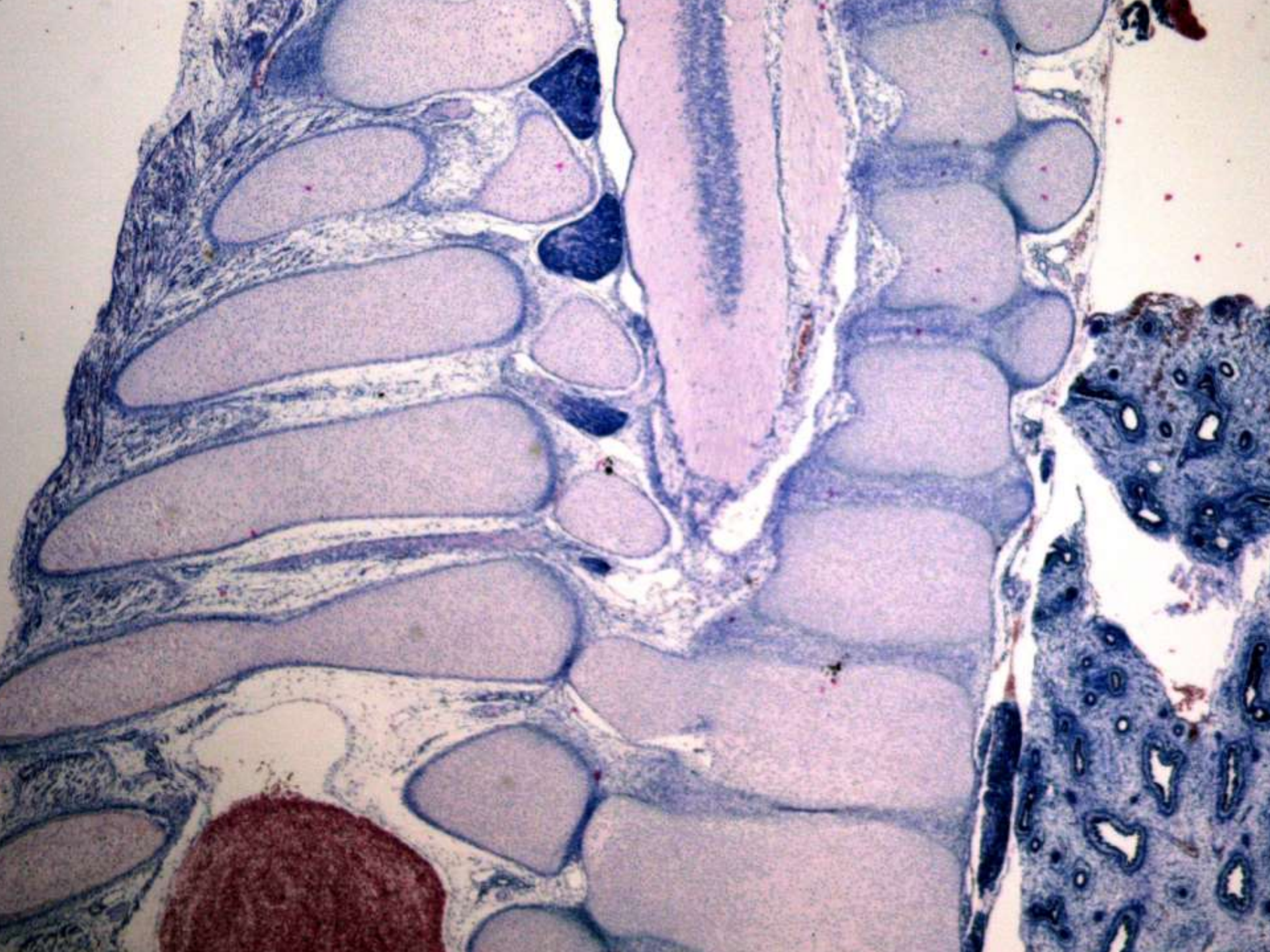

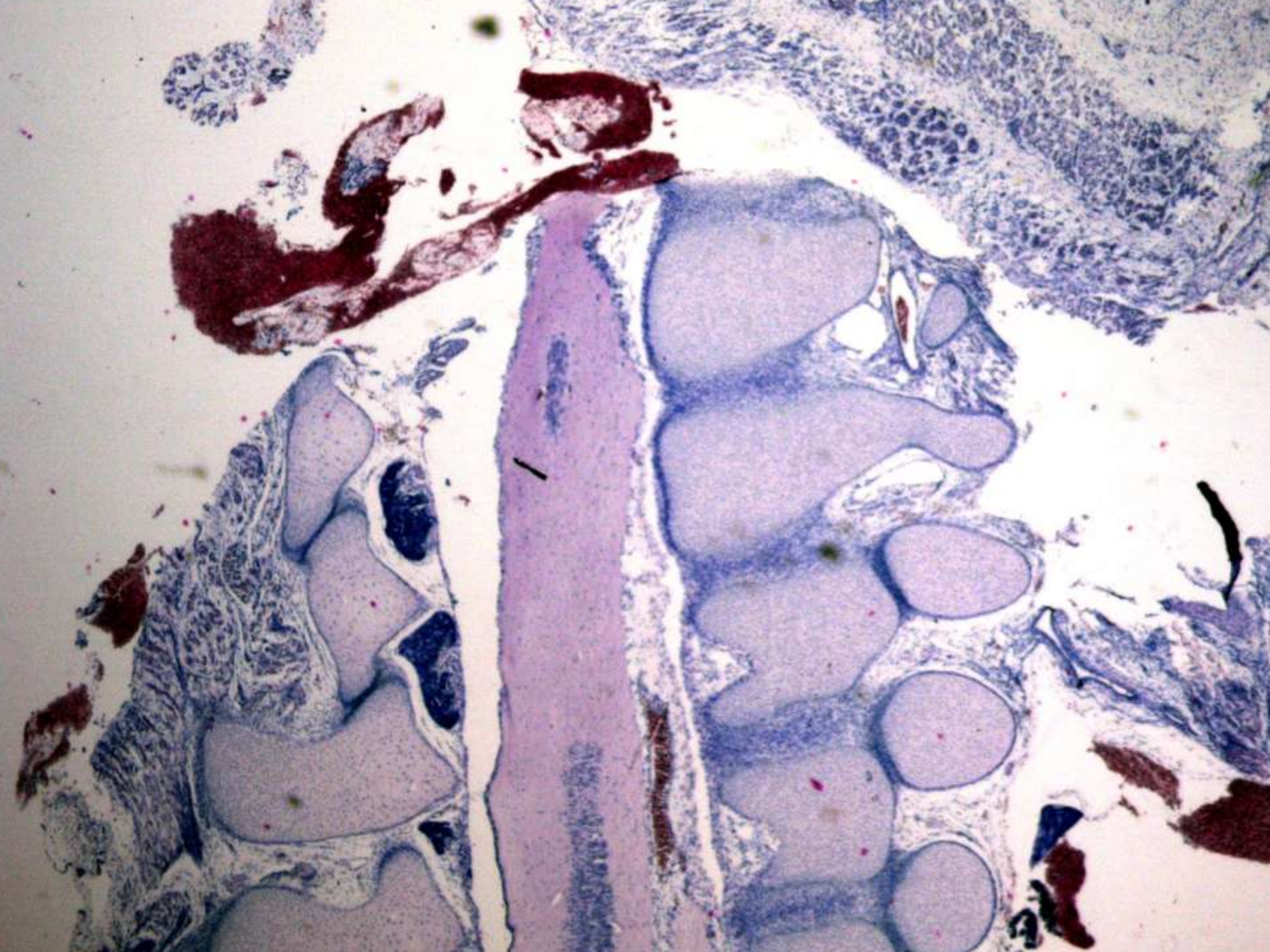

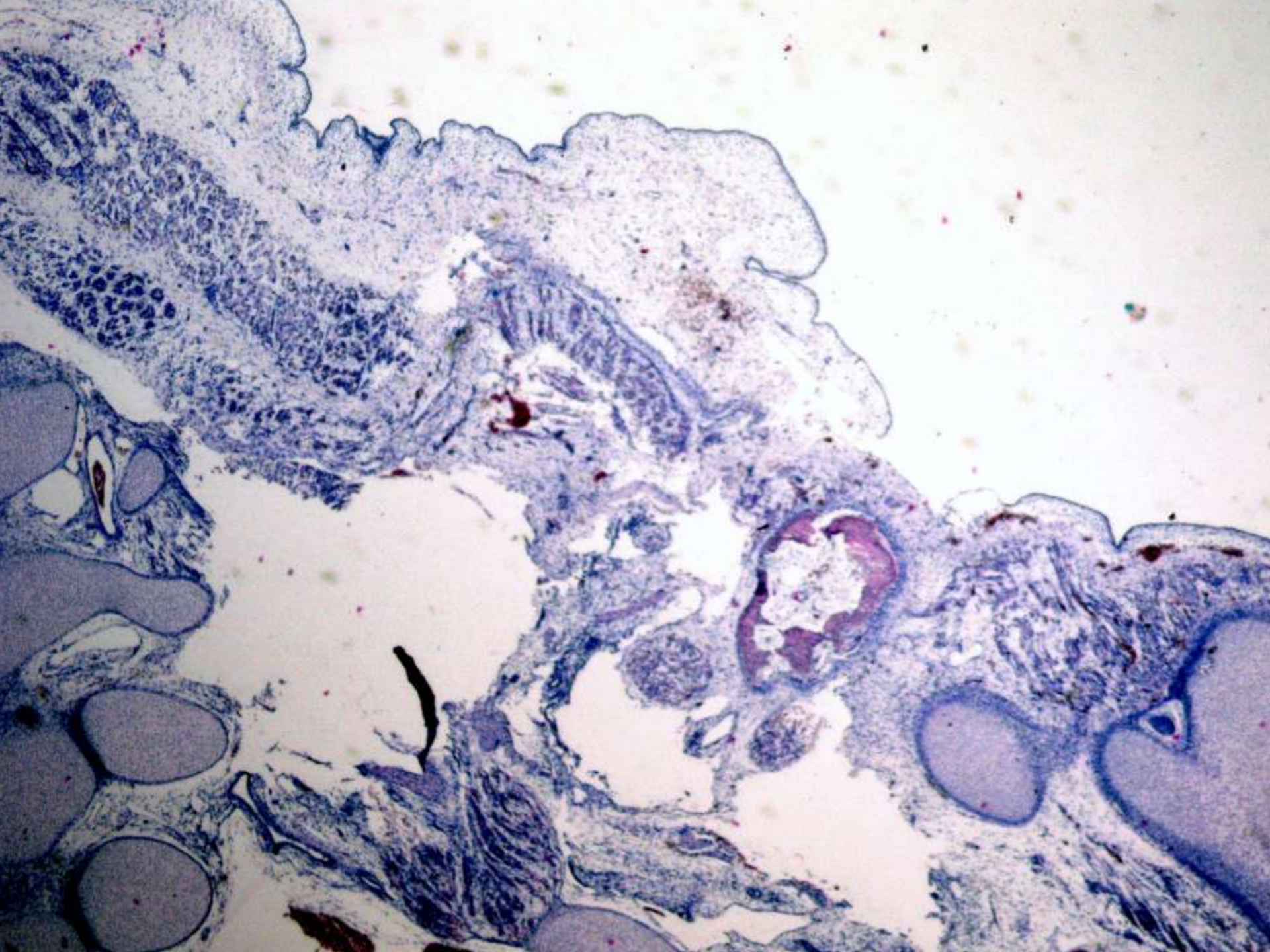

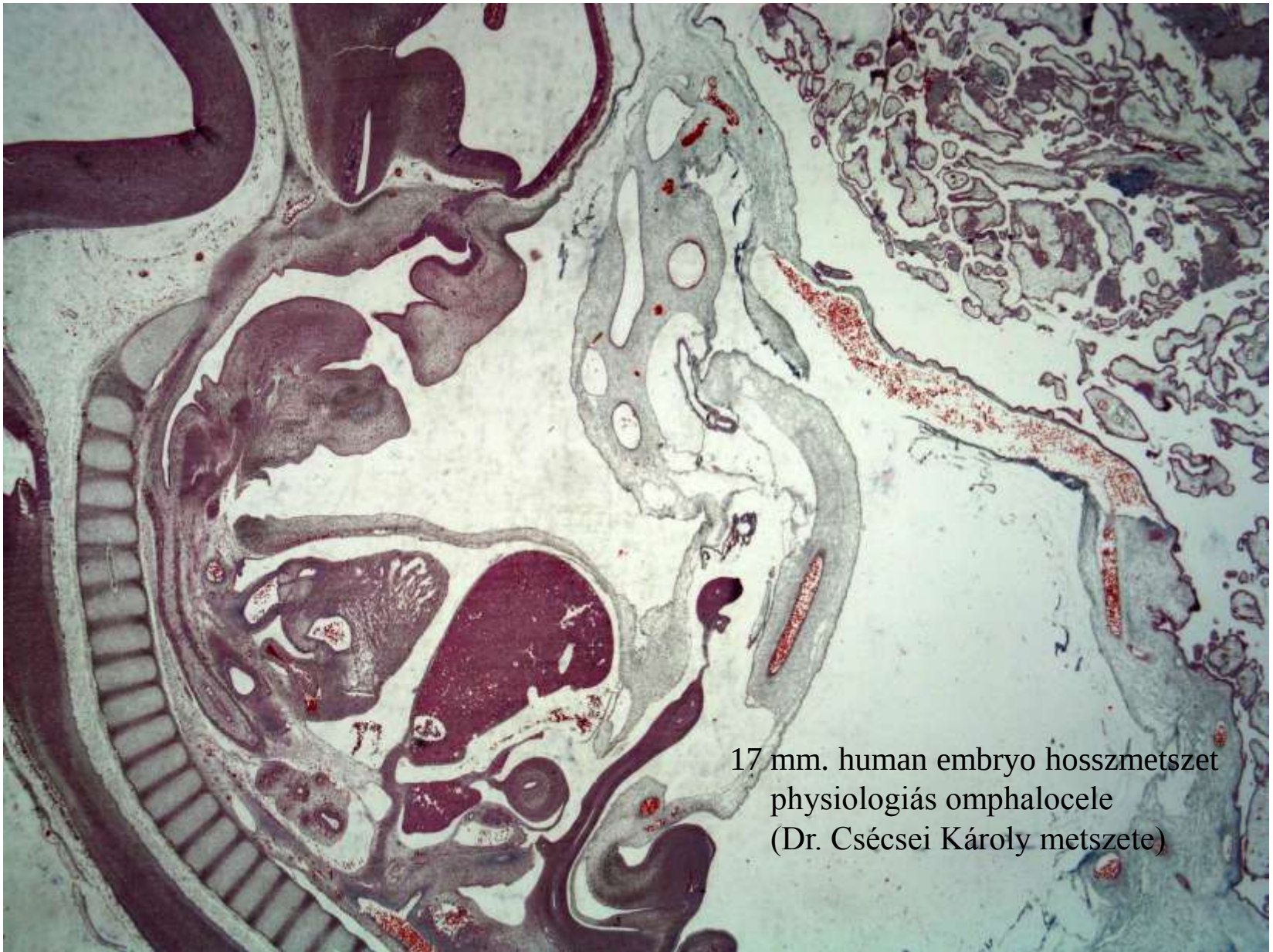

17 mm. human embryo hosszmetset
physiologiás omphalocele
(Dr. Csécsei Károly metszete)









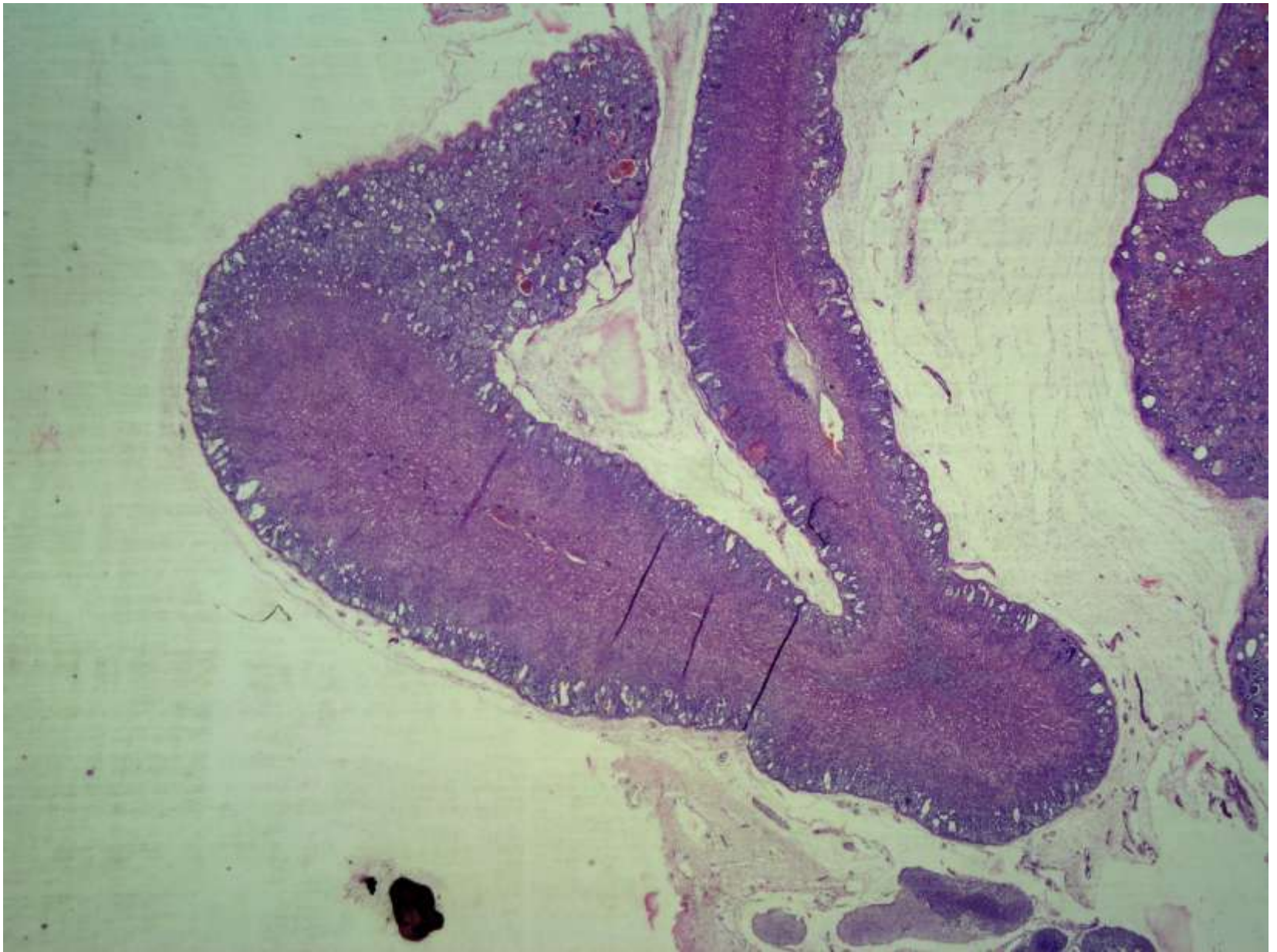

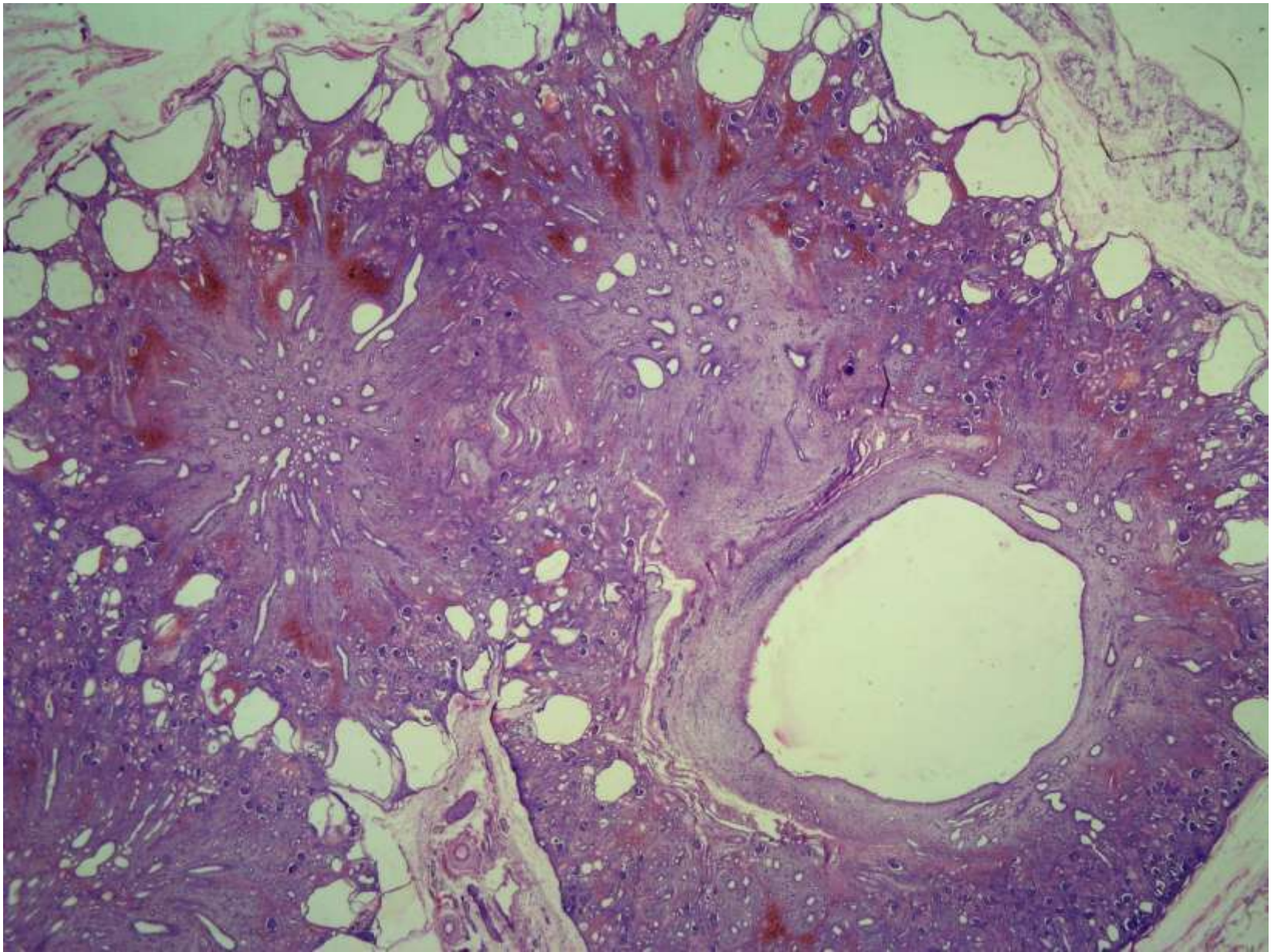

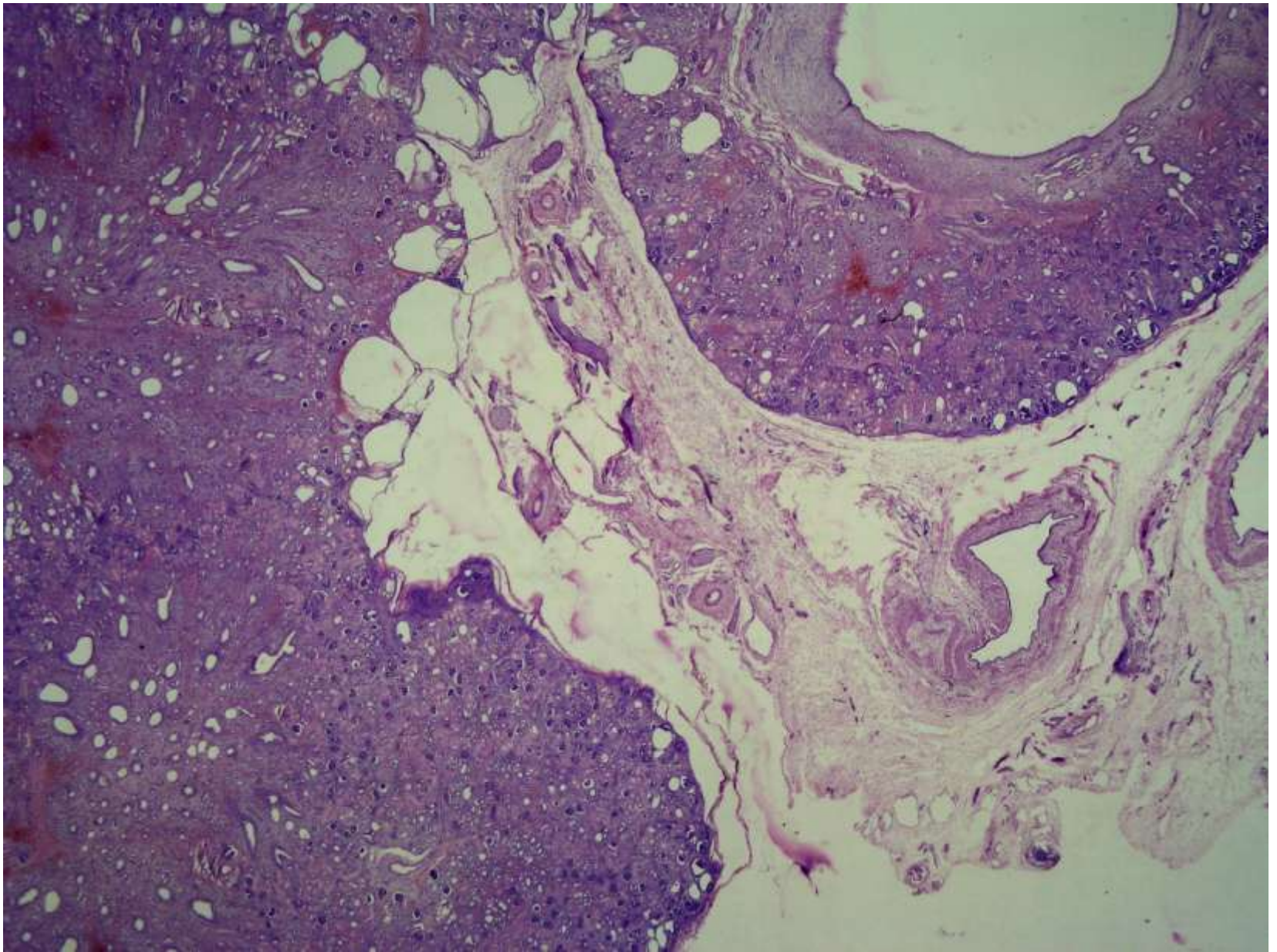

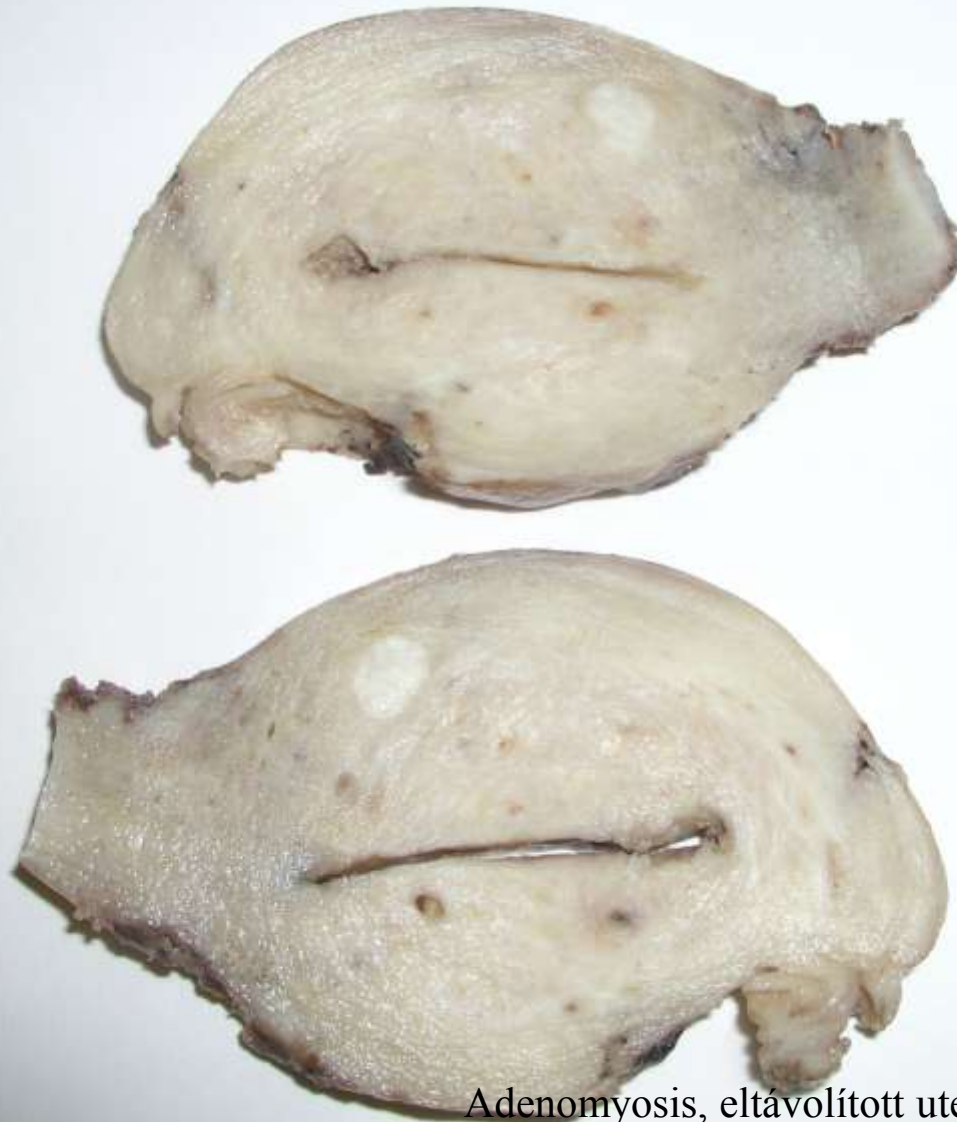

Adenomyosis, eltávolított uterus, műtéti preparatum
(Dr. Csécsesi Károly és Dr. Sipos József anyagából)



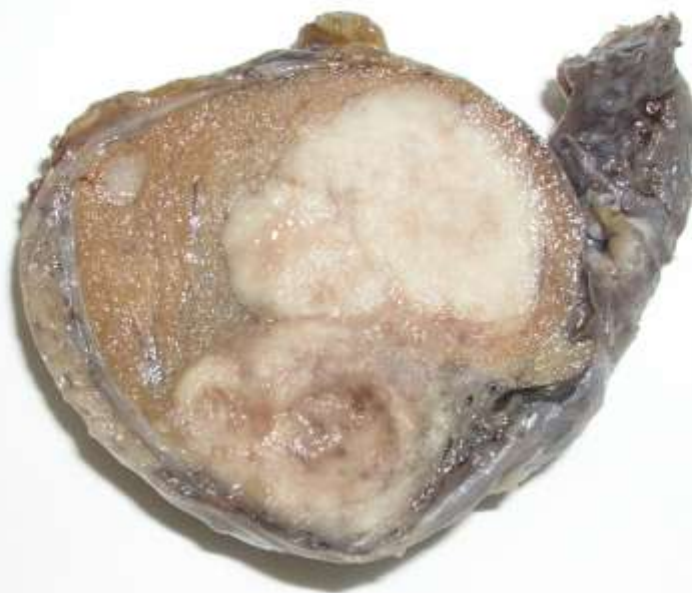

Adenomyosis, eltávolított uterus, műtéti preparatum
(Dr. Csécsai Károly és Dr. Sipos József anyagából)